REPRODUCTIVE SYSTEM



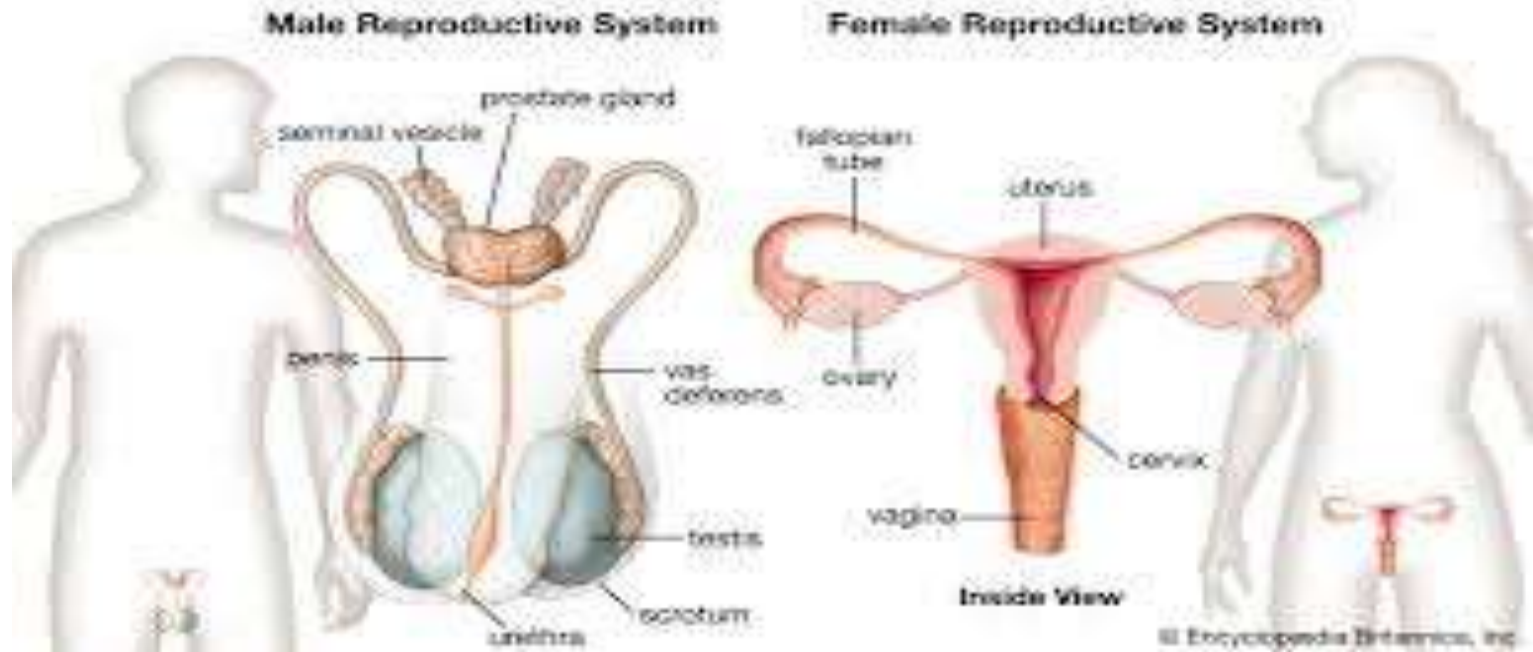

By:

Dr/Aisha Abdelnaser

Diagram illustrating the female external genitalia (vulva) and associated structures:

- Labia majora
- Labia minora
- Clitoris
- Urethra
- Vagina
- Anus

Genitalia: external reproductive organs



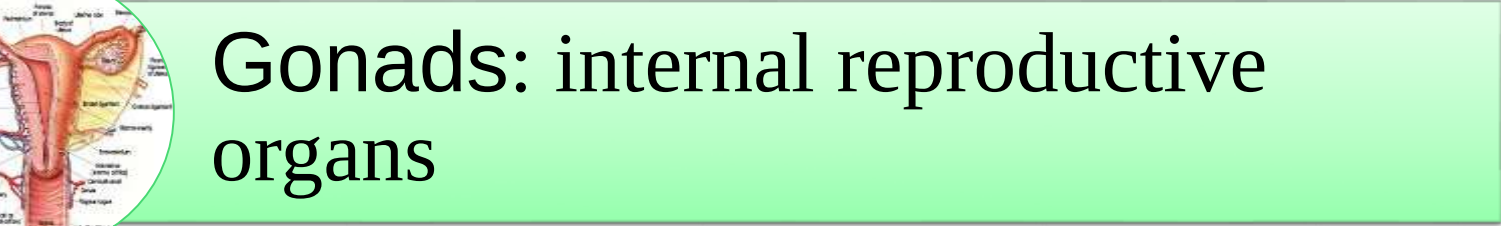

Gonads: internal reproductive organs



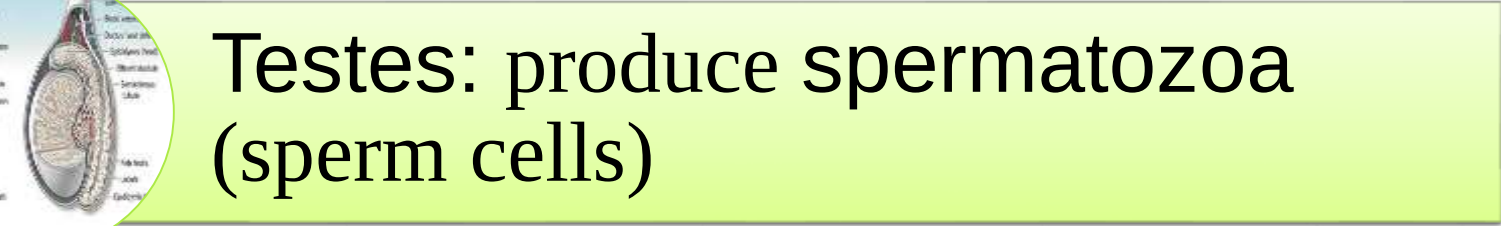

Testes: produce spermatozoa (sperm cells)

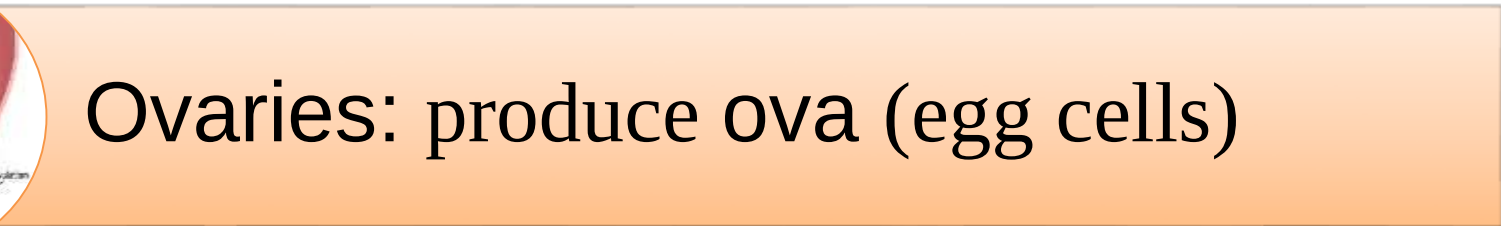

Ovaries: produce ova (egg cells)

FEMALE REPRODUCTIVE SYSTEM

Cervic/o

Female Pelvic Anatomy



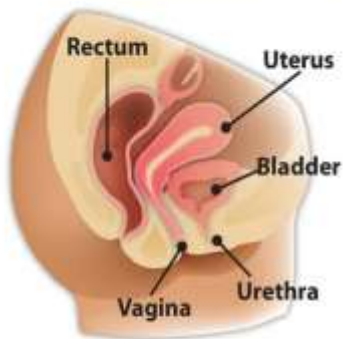

Cystocele



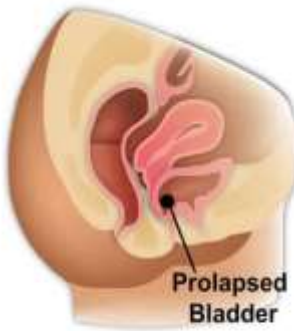

Uterine Prolapse



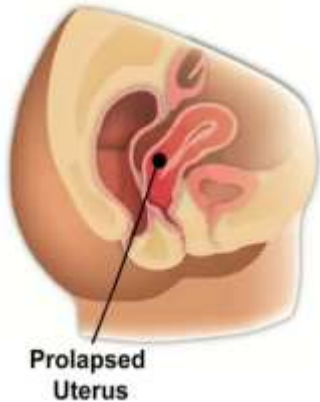

Rectocele



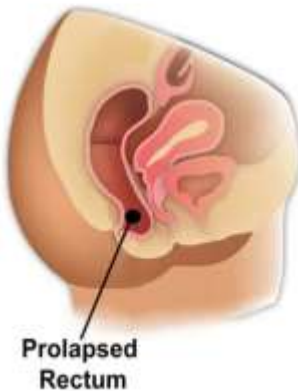

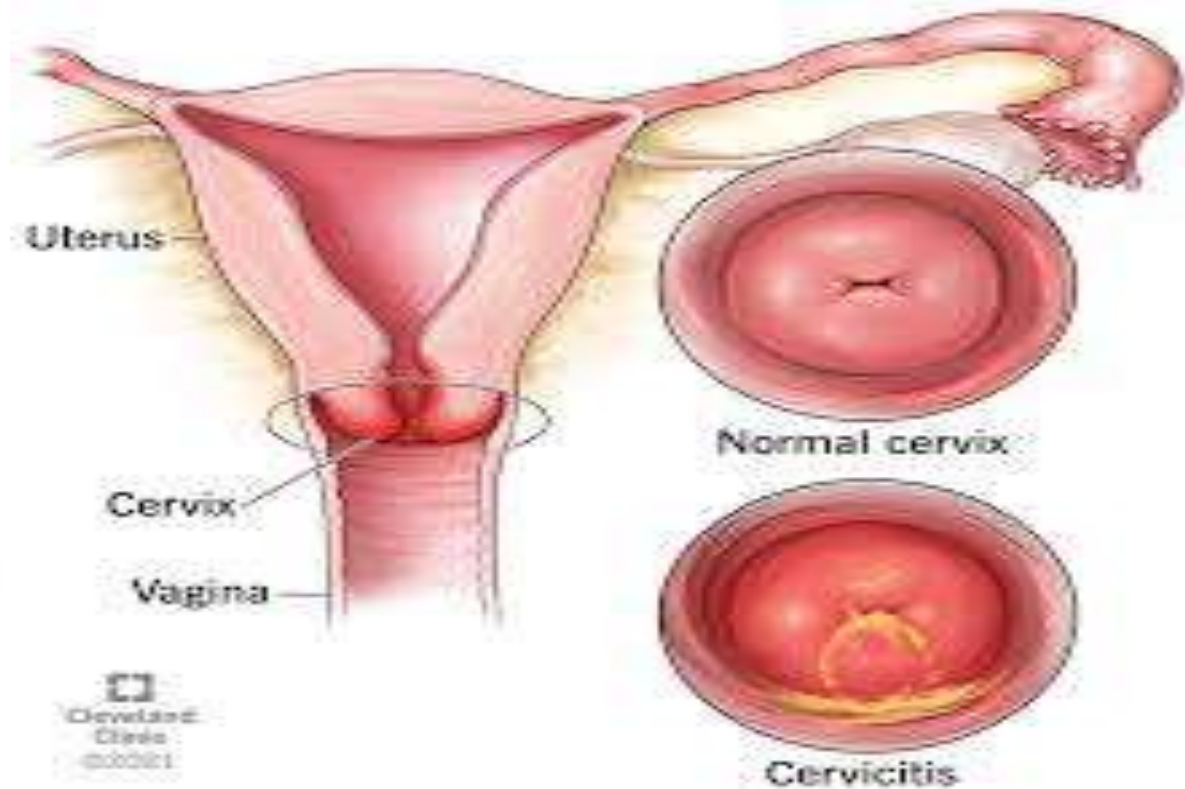

Colp/o Vagin/o

Gynec/o

Female



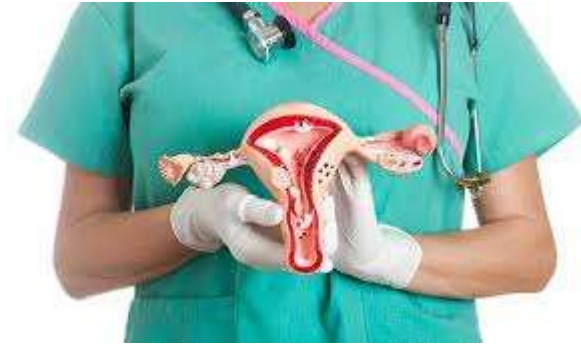

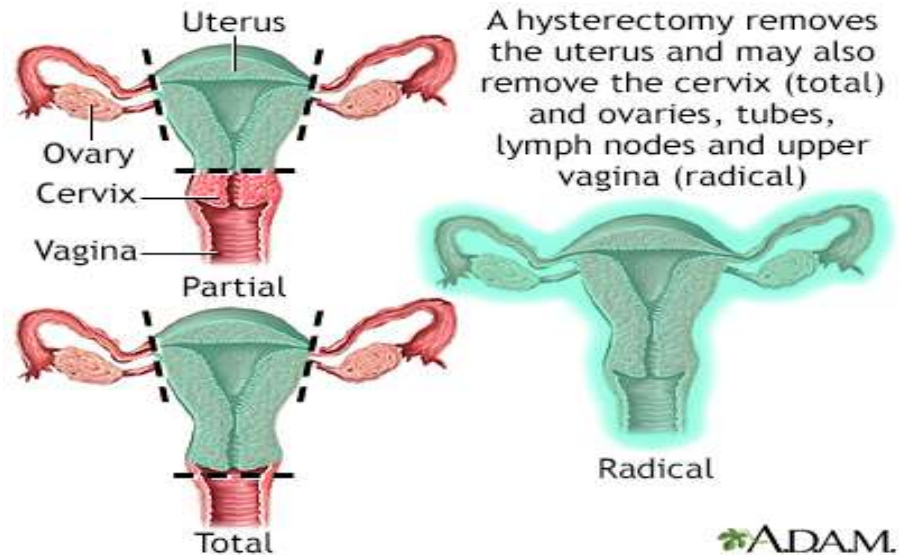

**Hyster/o,
Uter/o**

Metro/o

**uterine
tissue**

What is Metrorrhagia?



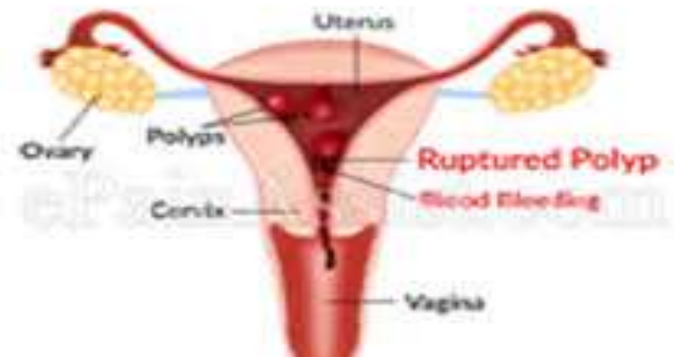

**Oophor/o,
Ovar/o**

Ovary



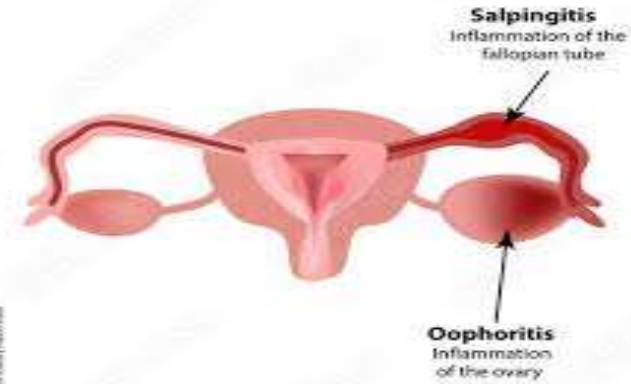

Salpingectomy

Unilateral Salpingectomy




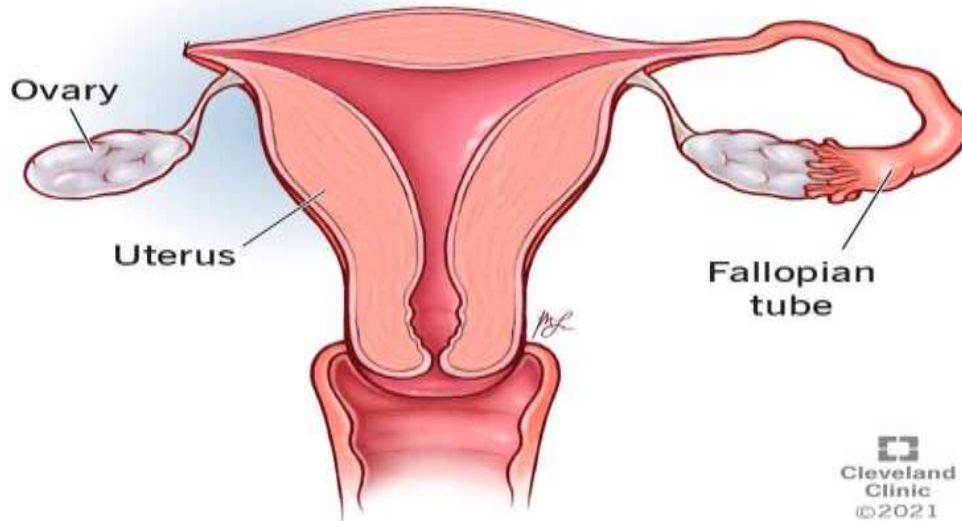

Cleveland
Clinic
©2021

salping/o

vulv/o /vulva



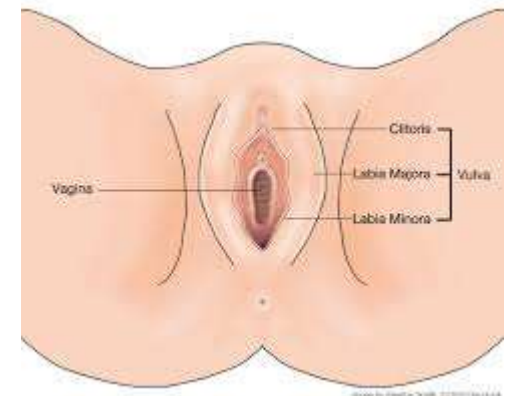

DISEASES, DISORDERS, AND DIAGNOSTIC TERMS

colposcopy

Examination of the cervix using special magnifying device (microscope)



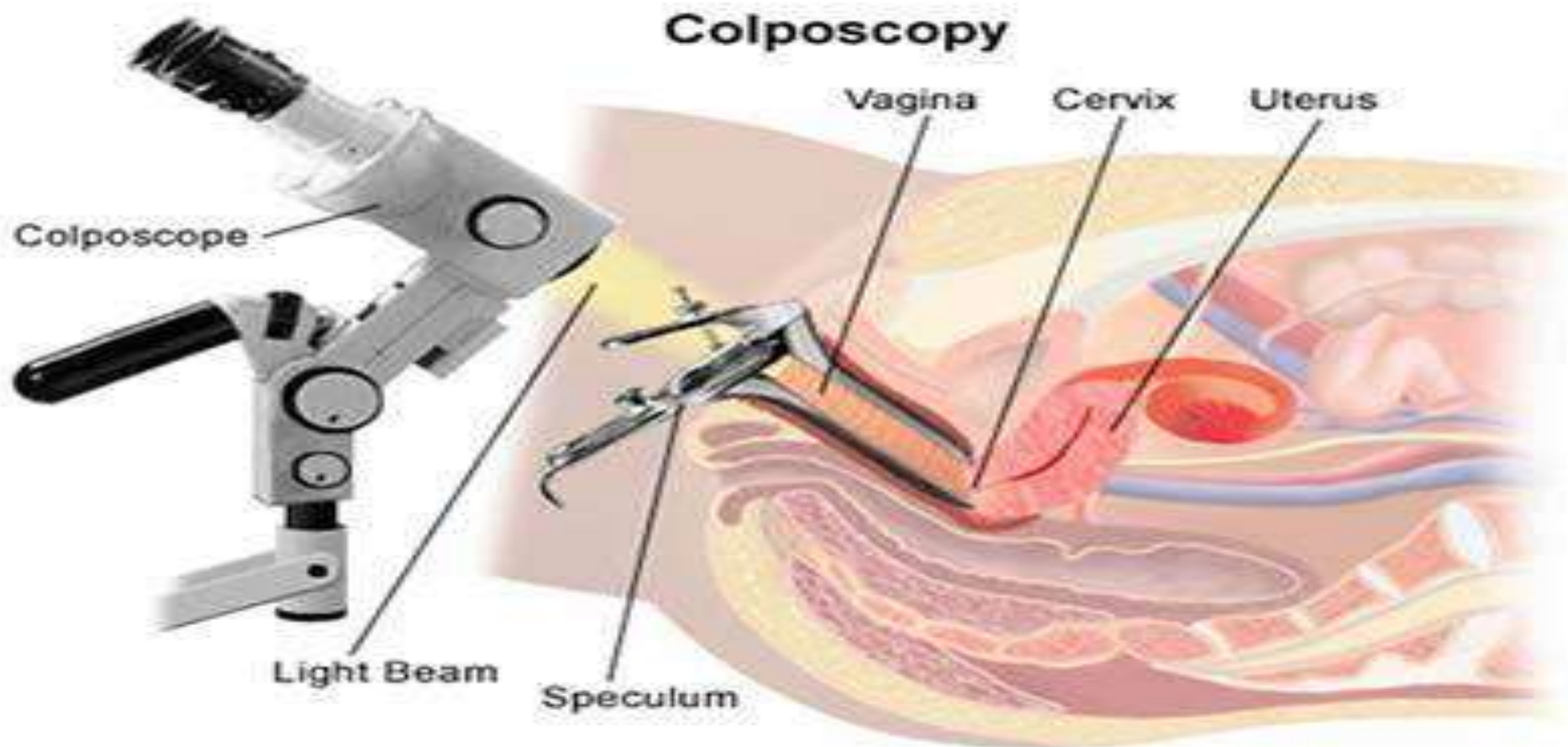

laparoscopy

Surgical diagnostic procedure used to examine the abdominal structures



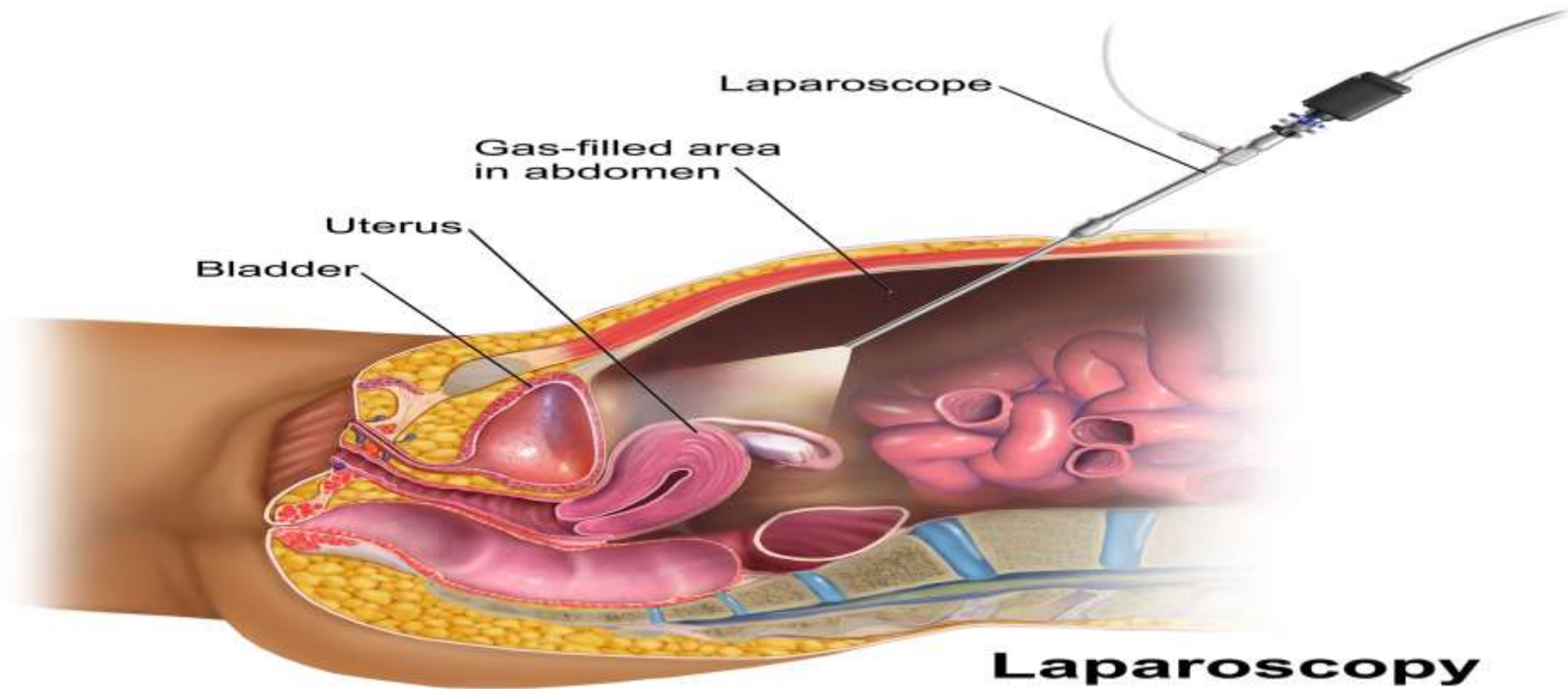

hysteroscopy

Direct visualization of the cervical canal and the uterine cavity hysteroscope

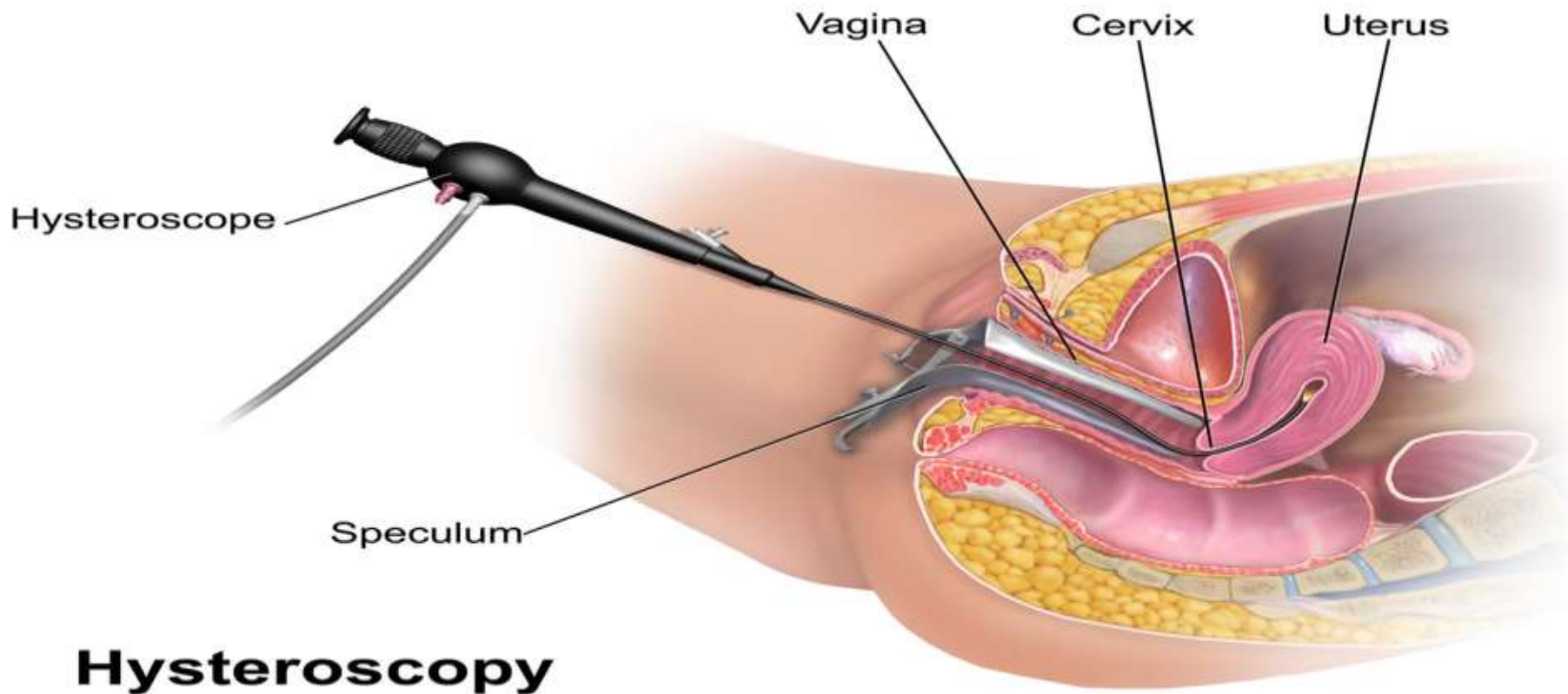

hysterosalpinography

X-ray examination of the uterus & fallopian tubes

How hysterosalpingogram (HSG) works

HSG test is done to know the blockage of the fallopian tubes



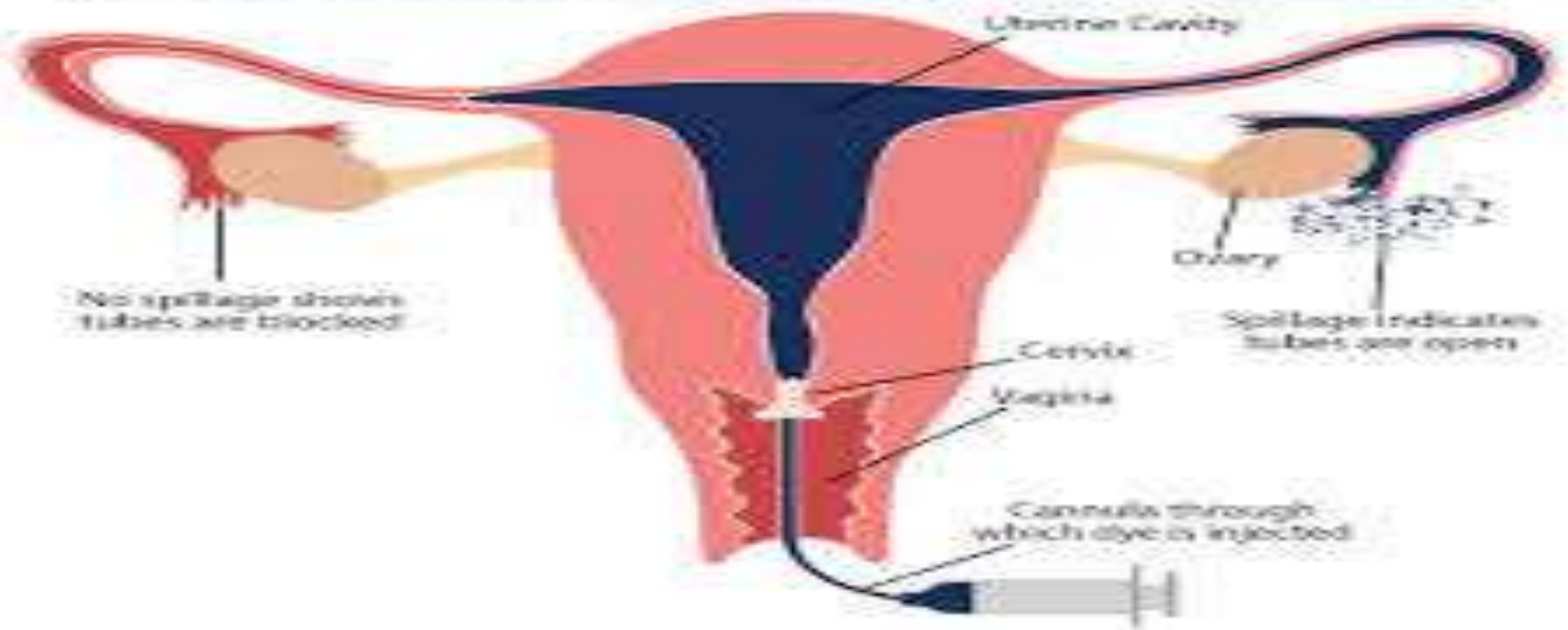

men/o =
month

- amenorrhea

rrhea =
discharge

- dysmenorrhea

rrhagia =
hemorrhage

- menorrhagia

Surgical and Therapeutic Interventions



IVF

Infertility



HRT

amenorrhea
&
menopause



Contraception

prevention
of
pregnancy
and
sexually
trans-mitted
illness

PREGNANCY AND CHILDBIRTH

The suffix -natal refers to birth.

Prenatal

Postnatal

Perinatal

Neonatal

Gravidity pertains to pregnancy.



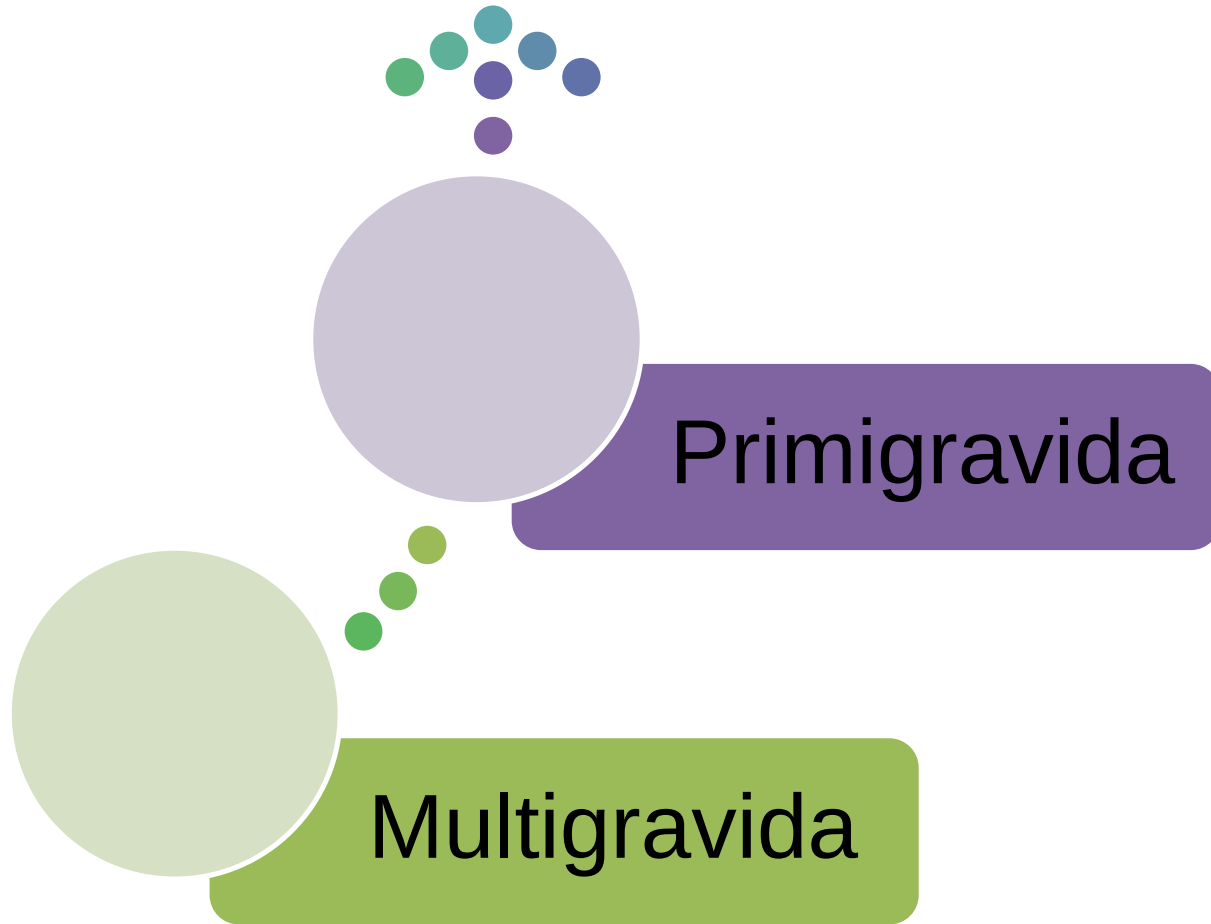

PARITY DENOTES THE NUMBER OF BIRTHS OR DELIVERIES.

Unipara



Multipara



Nullpara



MAMMOGRAPHY

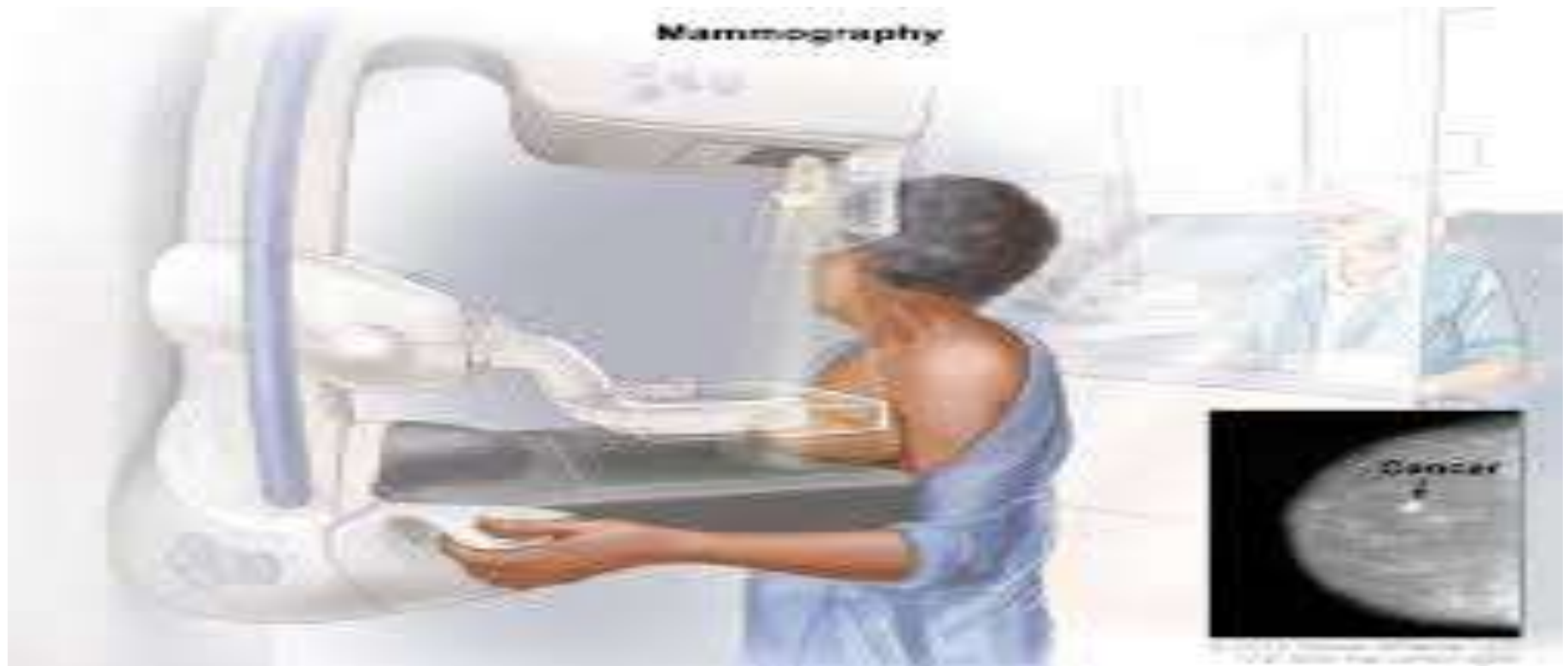

mamm/o + graphy :radiographic examination of the breast

LUMPECTOMY

lump + ectomy : removal of a breast lump

Lumpectomy



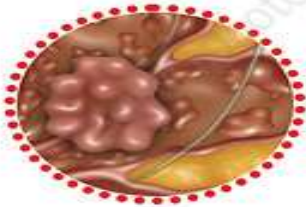

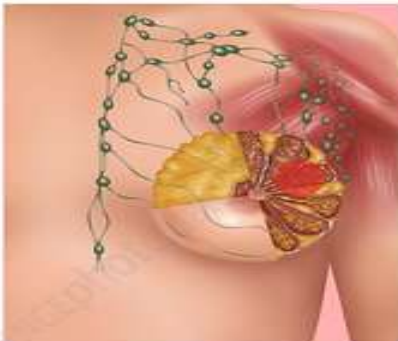

1

Breast Lump



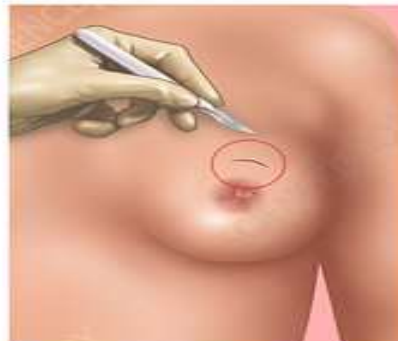

2

Incision



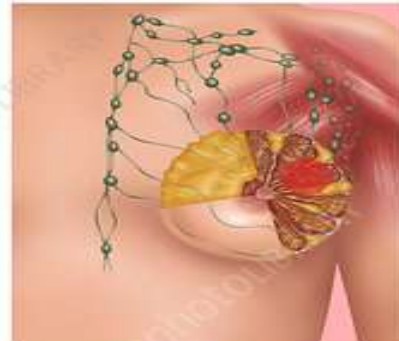

3

Removal of
lump and
nearby tissue

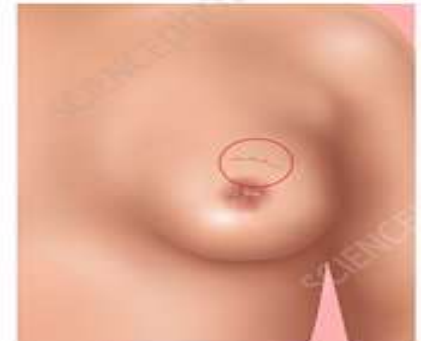

4

Incision repair

MASTECTOMY

mast/o + ectomy : removal of the breast



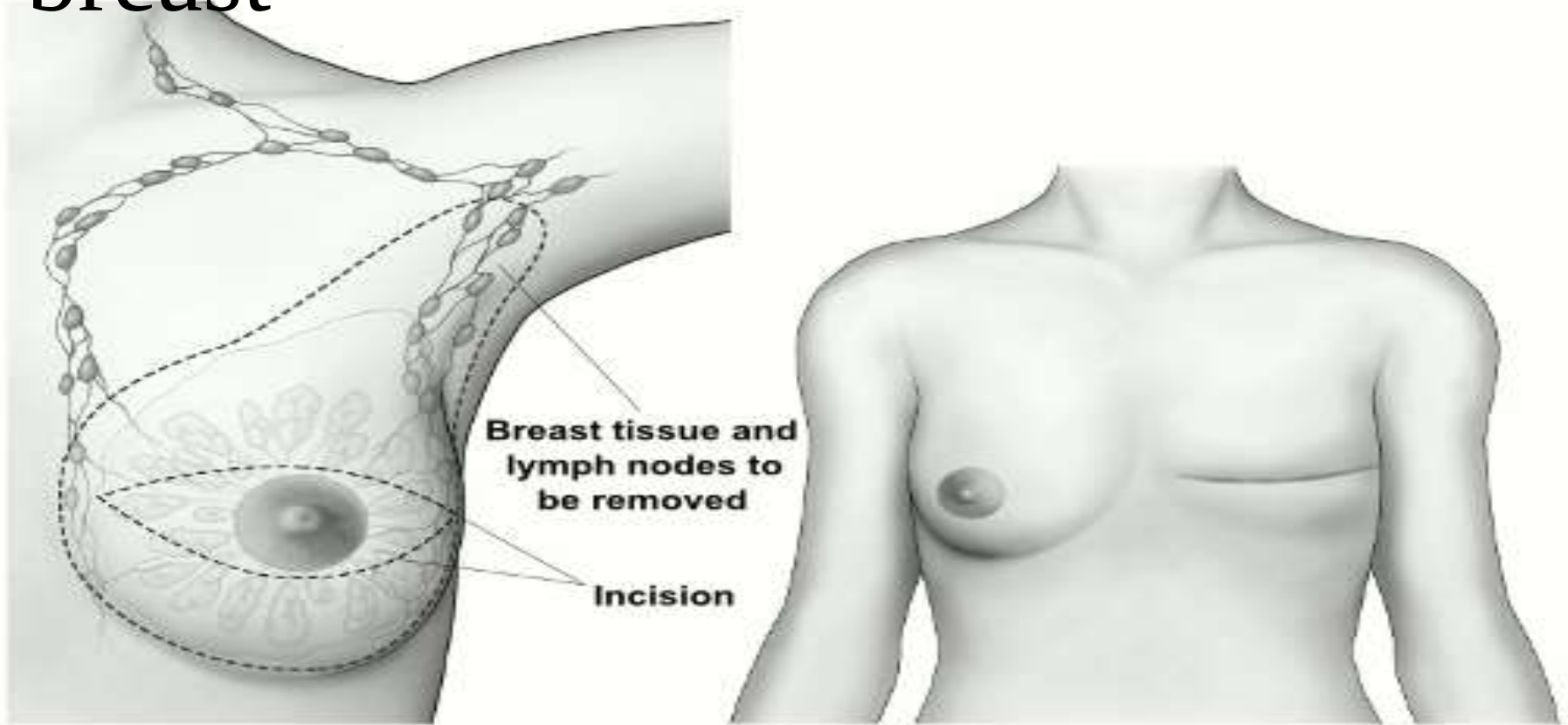

Postoperative appearance

Modified radical mastectomy

MASTITIS

mast/o + itis :inflammation of the breast

